

Angle's class II Deep bite

ORTHODONTIST'S NAME

CODE : I

I = TWEED COURSE INSTRUCTOR, M = TWEED MEMBER, A = APPLICANT FOR MEMMBERSHIP

DIFFERENTIAL DIAGNOSIS AND CLINICAL ANALYSIS

PATIENT'S FIRST NAME : INI LAST NAME :

BEGIN TX. AGE 24 Y 0M SEX F BIRTHDAY 1987 / 2 / 23 TREATMENT TIME : 40 MONTHS

DATE	NORMAL		PRE-TX		PROGRESS		FINAL		POST-TX		READOUT START					
											7	6	5	5	6	7
FMIA	67		74.0				65.0		63.0		U					
FMA	25		24.5				24.0		24.0		L					
IMPA	88		81.5		180.0		91.0		93.0							
SNA	82		89.0				89.0		89.0		U					
SNB	80		84.0				84.0		84.0		L					
ANB	2		5.0		0.0		5.0		5.0							
AO-BO	2mm		-2.0 mm			mm	-2.0 mm		-2.0 mm		DIAGNOSIS:					
OCC PLANE	10		15.0				14.5		15.0							
Z ANGLE	75		79.5				81.0		82.0							
UPPER LIP			16.5 mm			mm	13.0 mm		11.0 mm							
TOTAL CHIN			14.5 mm			mm	13.0 mm		13.0 mm		B. Dental :					
POST. FACIAL HT.	45mm		46.0 mm			mm	46.0 mm		46.0 mm							
ANT. FACIAL HT.	65mm		66.0 mm			mm	65.5 mm		65.5 mm							
FAC. HT. INDEX	0.69		0.70		####		0.70		0.70		C. Perio :					
FAC. HT. CHANGE	2:1		XXXX		/		/		/							
MAND. CUSPID WIDTH			25.5 mm			mm	26.5 mm		26.5 mm							
MAND. MOLAR WIDTH			41.0 mm			mm	42.0 mm		42.0 mm		D. Facial :					

CRANIAL FACIAL ANALYSIS

CRANIAL FACIAL ANALYSIS			
	Ceph.	Difficulty	
Normal Range	Value	Factor	Difficulty
FMA 22-28	24.5	5	0
ANB 1-5	5.0	15	0
Z-ANGLE 70-80	79.5	2	0
OCC. PLANE 8-12	15.0	3	9
SNB 78-82	84.0	5	10
PFH/AFH 0.65-0.75	0.70	3	0
C.F. Difficulty Total			19
TOTAL SPACE ANALYSIS			
		Difficulty	
Anterior		Factor	Difficulty
Tooth Arch Disc.	-4.0	1.5	-6.0
Headfilm Disc.	2.0	1	2.0
Total	-2.0		
Mid Arch			
Tooth Arch Disc.	0.0	1.0	0.0
Curve of Spee	1.5	1.0	1.5
Total	1.5		
Horizontal Occlusal Disharmony			
(Class II or Class III)	4.0	2.0	8.0
Posterior			
Tooth Arch Disc.	11.0		
(-)expected Inc.			
Total	11.0	0.5	5.5
Space Analysis Total		Space Analysis	
	10.5	Difficulty Total	11.0
DIFFICULTY INDEX :			
C.F. Difficulty Total		19.0	Mild 0 - 60
Space Analysisi Difficulty Total		11.0	Moderate 60 - 120
Total Difficulty		30.0	Severe over 120

E. Habits :

1. Thumb Sucker
2. Tongue Thrust
3. Bruxism

F. Joint Health :

TRERATMENT PLANNING, TIMING

EXTRACTIONS: Non

MAXILLARY

RIGHT LEFT

MANDIBULAR

RIGHT LEFT

(Please Indicate Missing Teeth)

Oral Photos

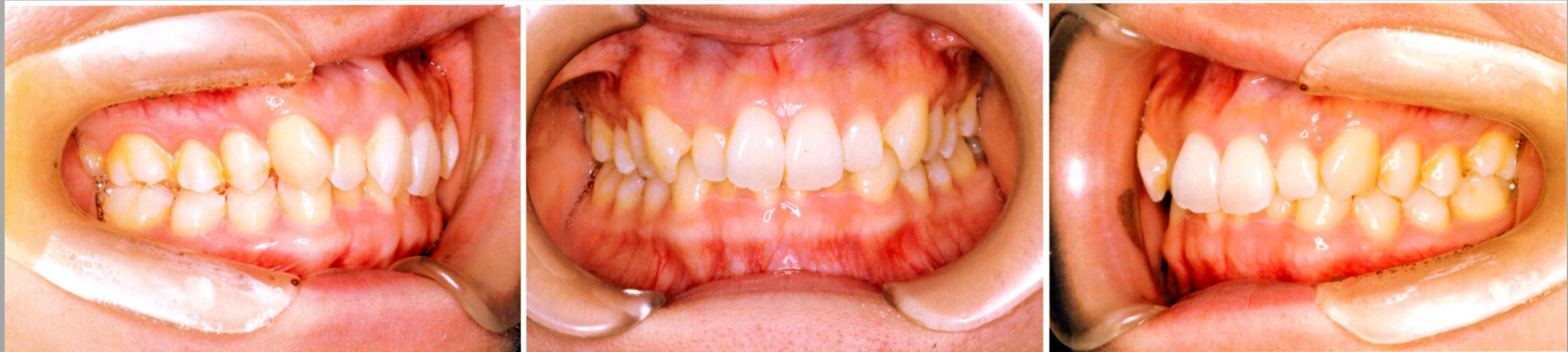

Pre Treatment

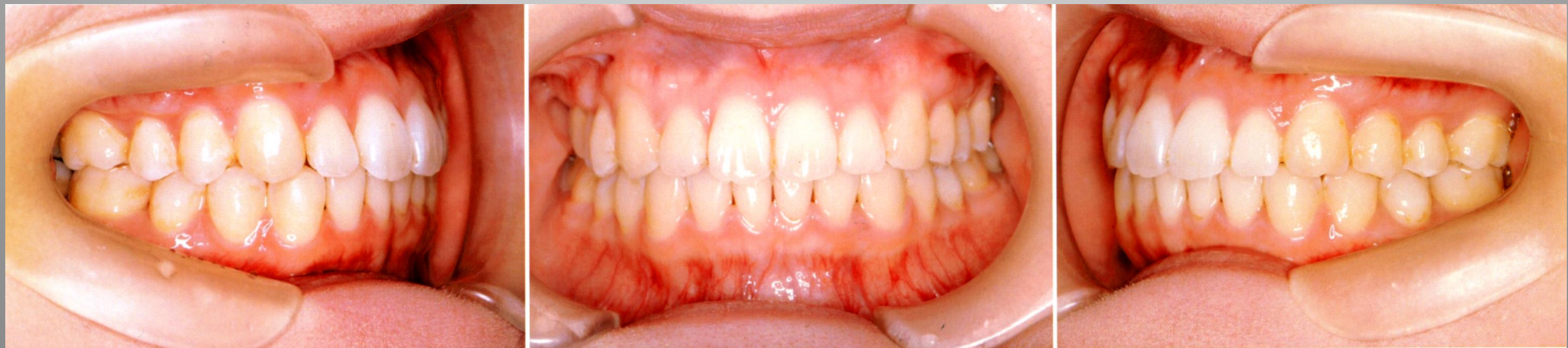

Post Treatment

Oral Photos

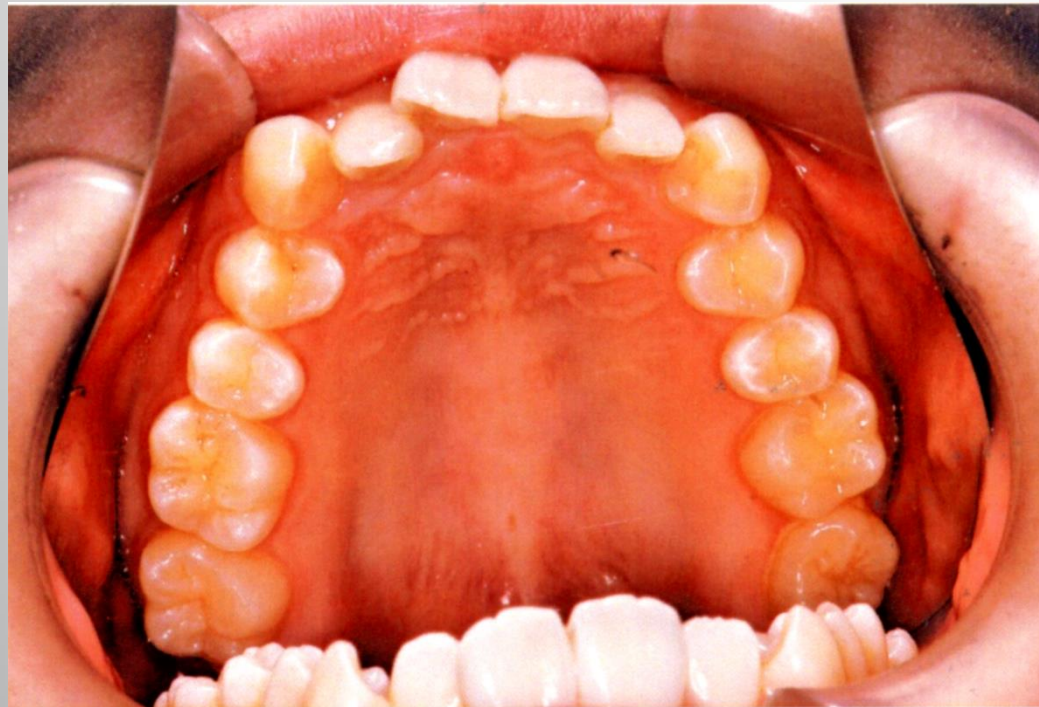

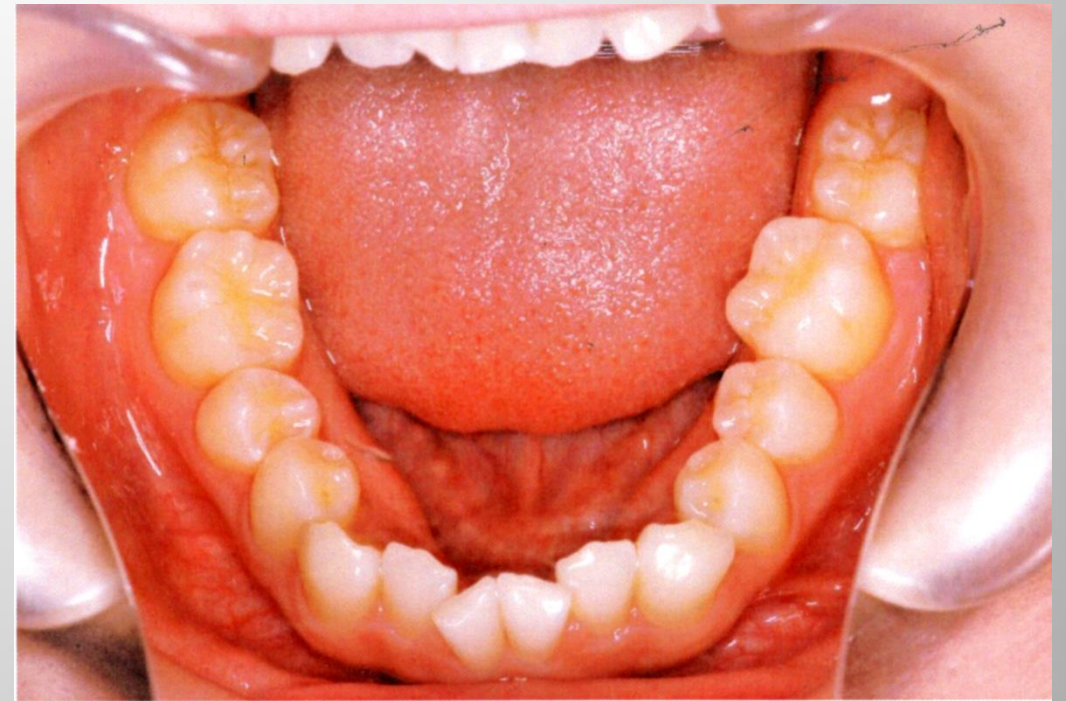

Pre Treatment

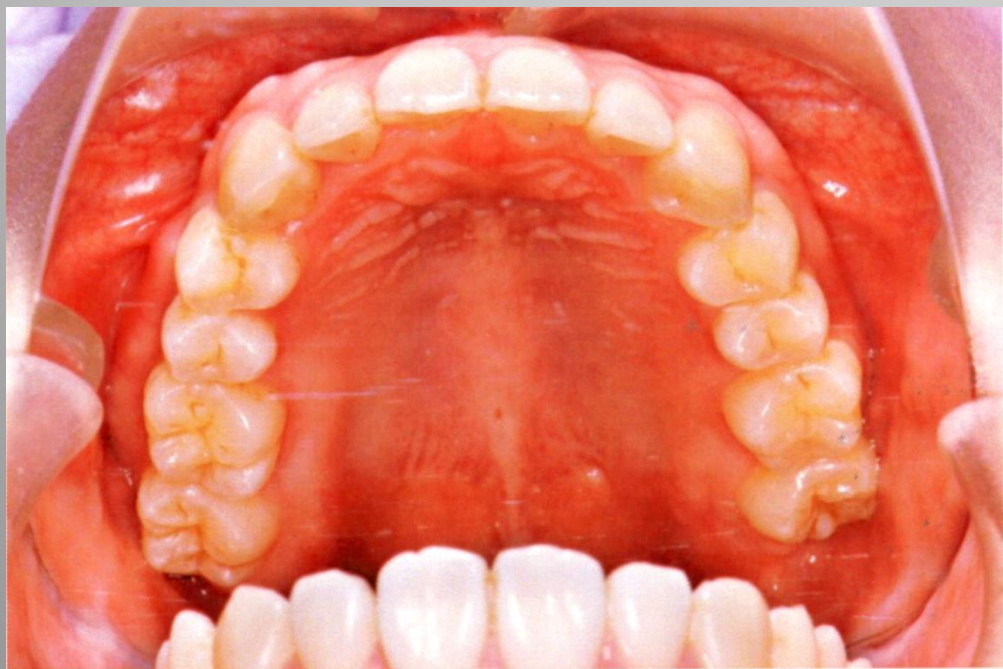

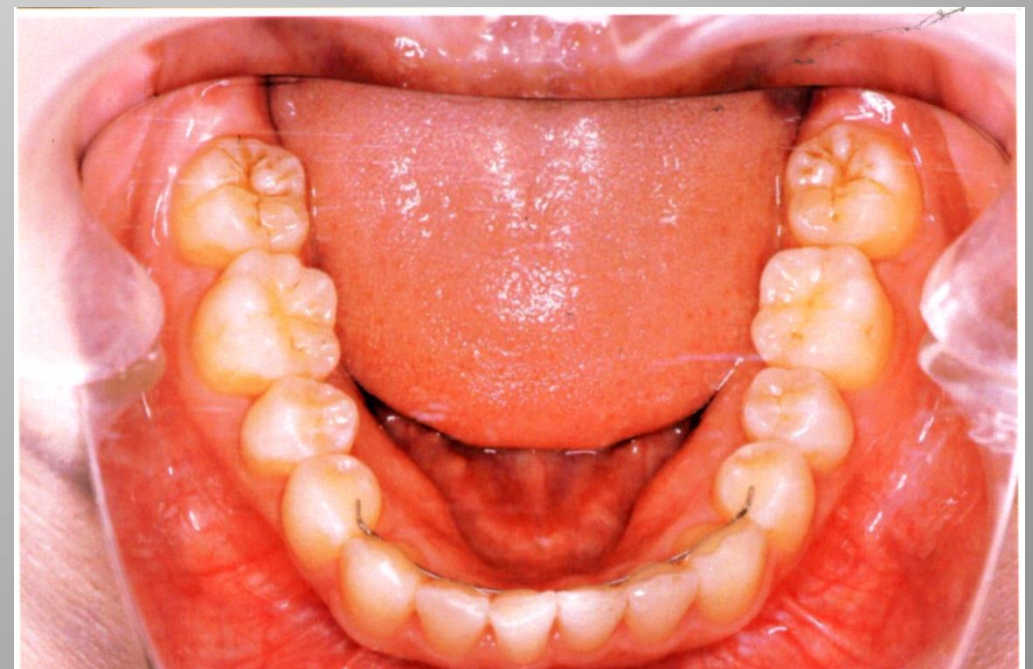

Post Treatment

Panorama X ray Photos



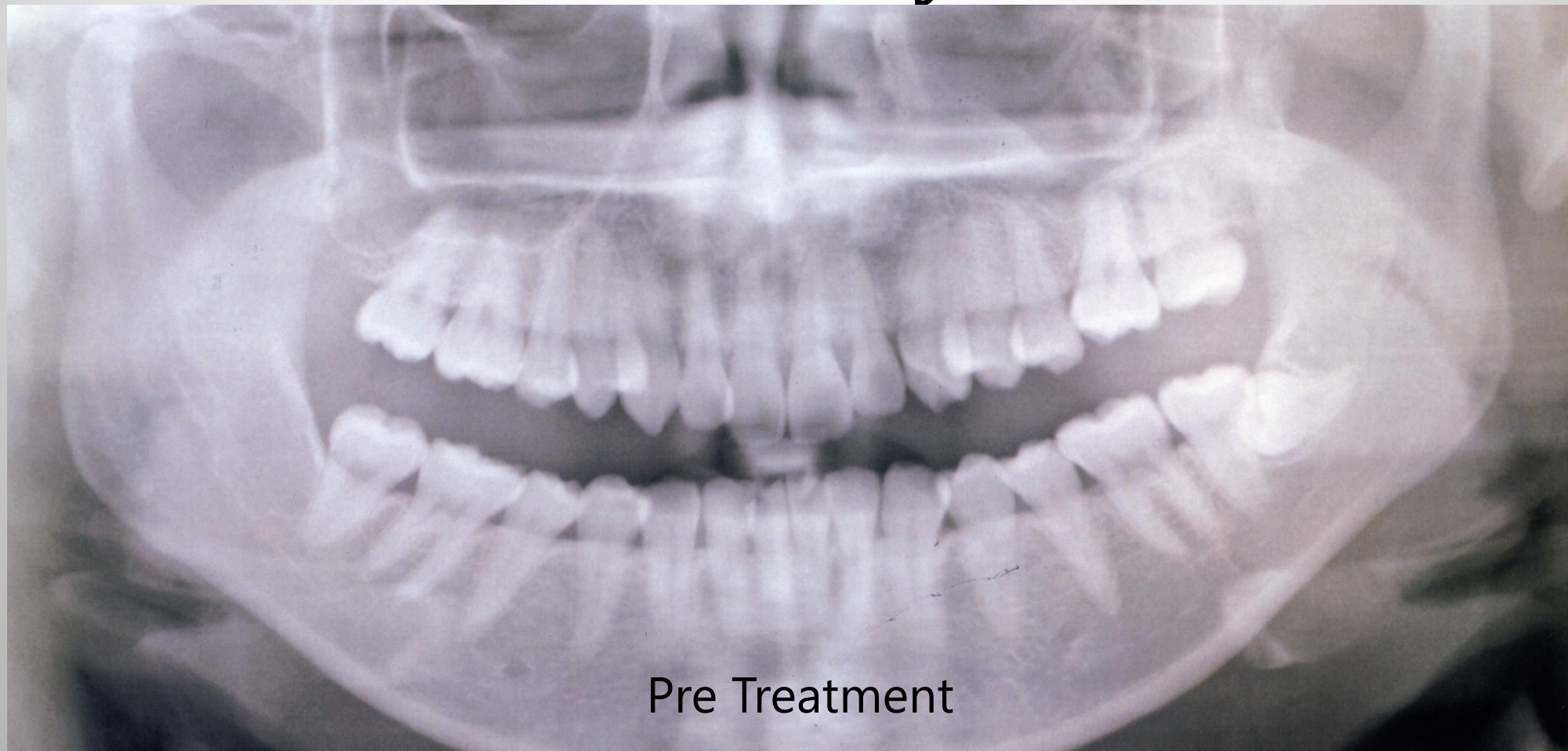

Pre Treatment



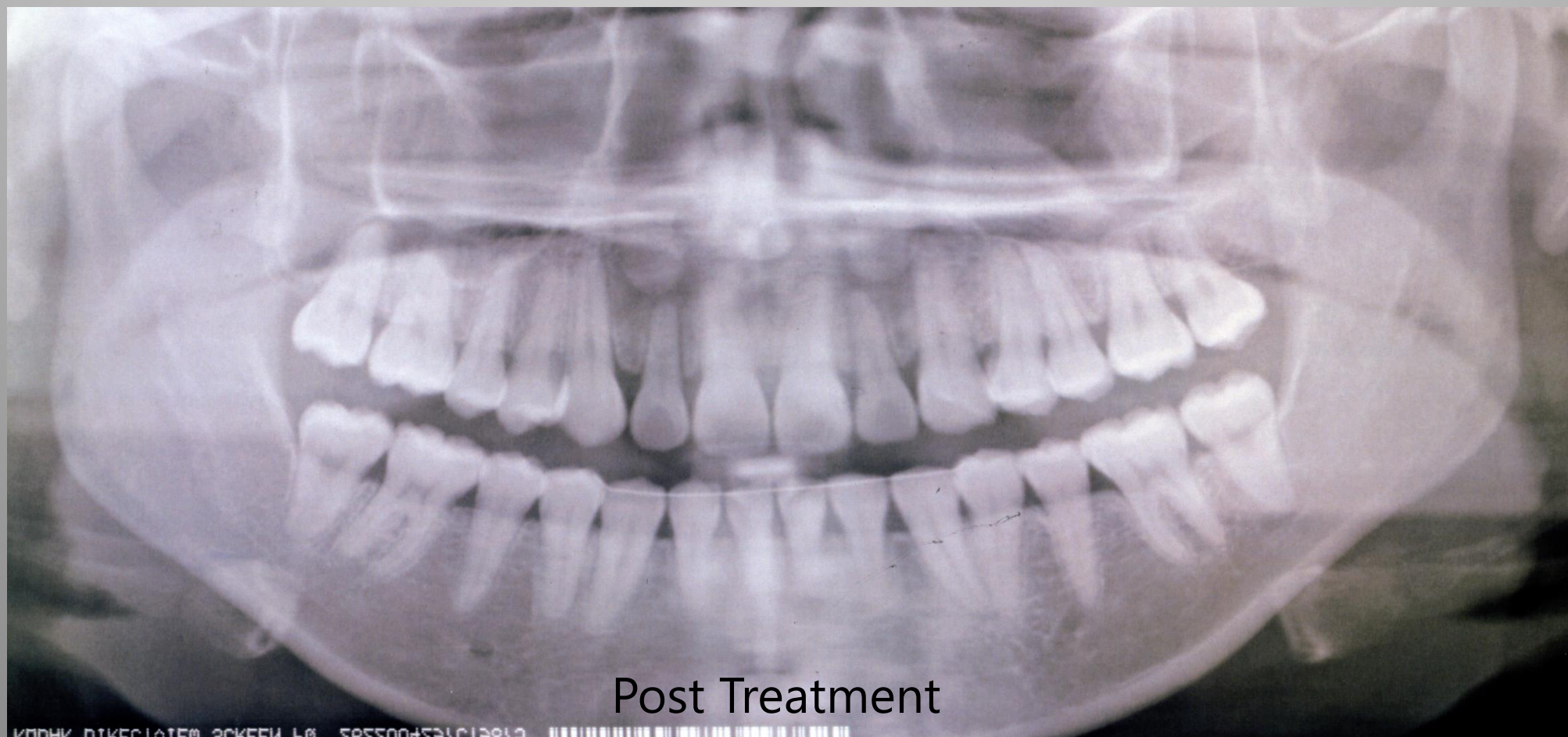

Post Treatment

Cephalo X ray Photos



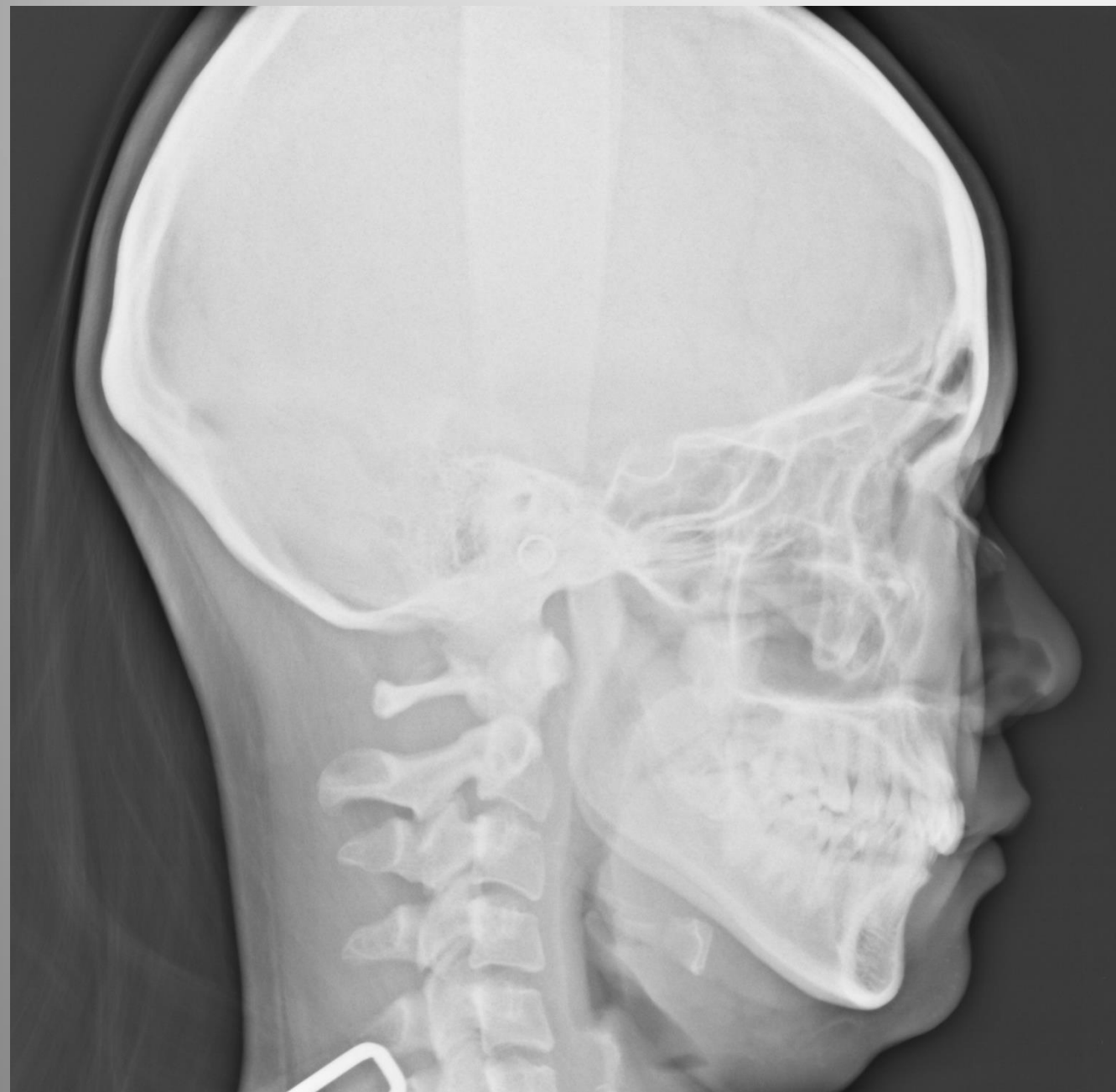

Pre Treatment



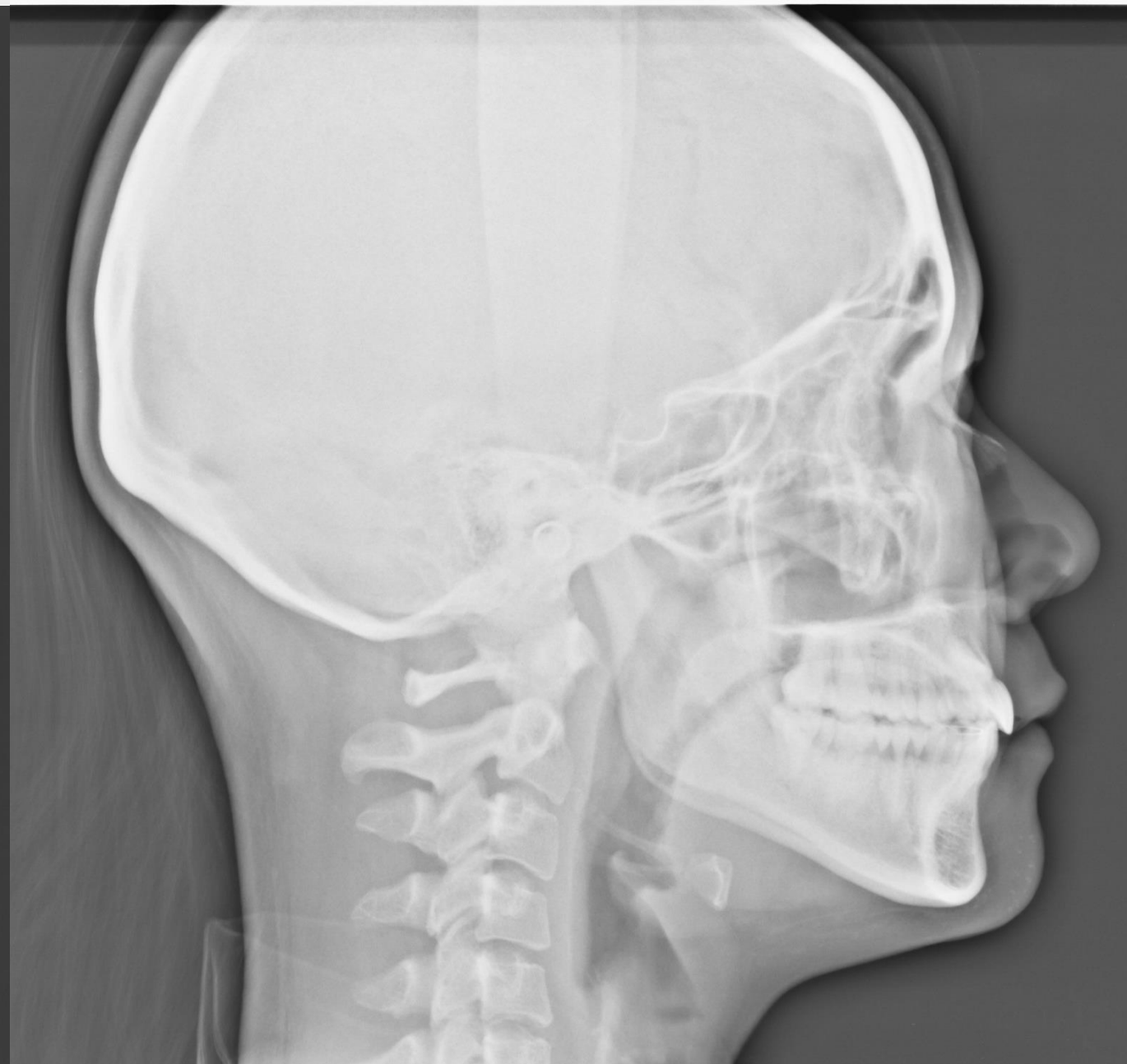

Post Treatment



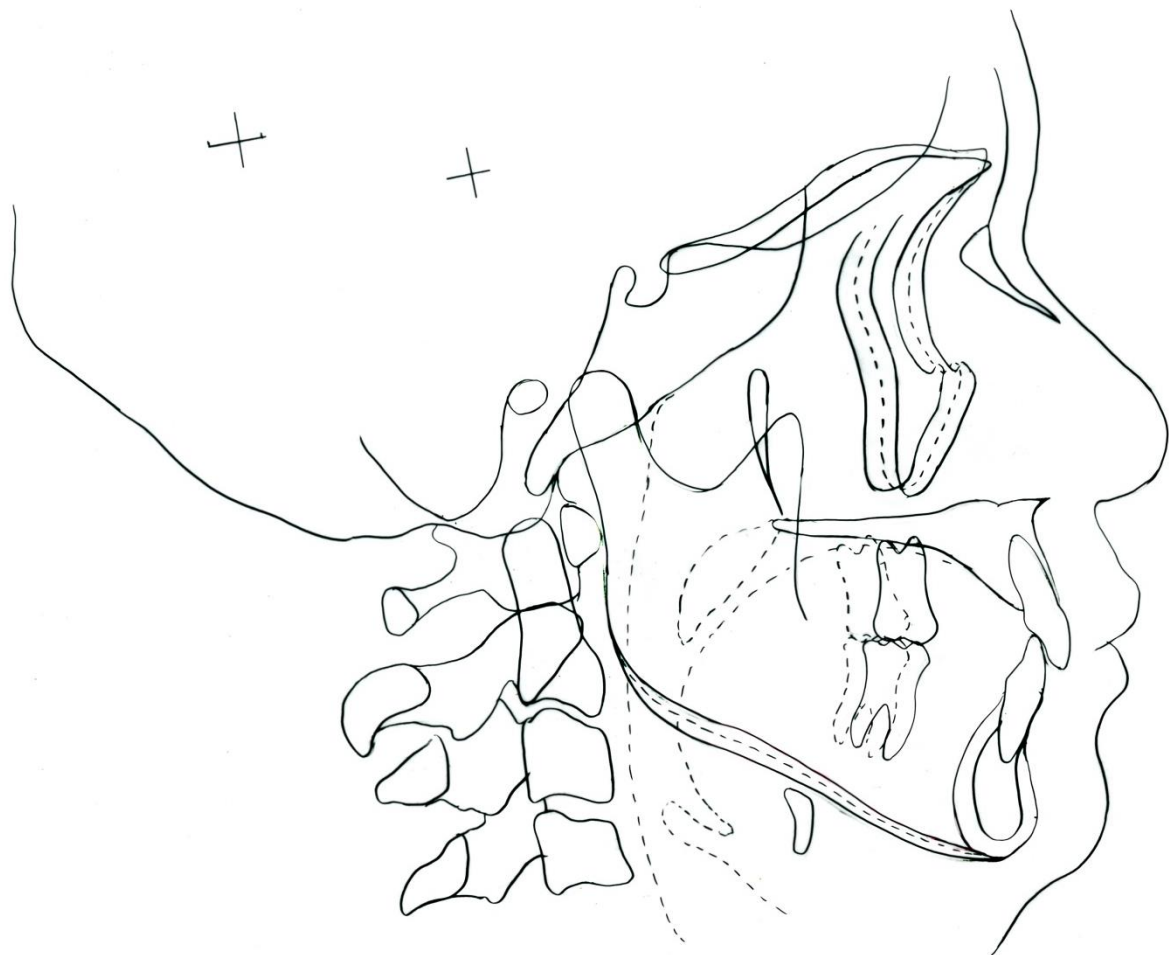

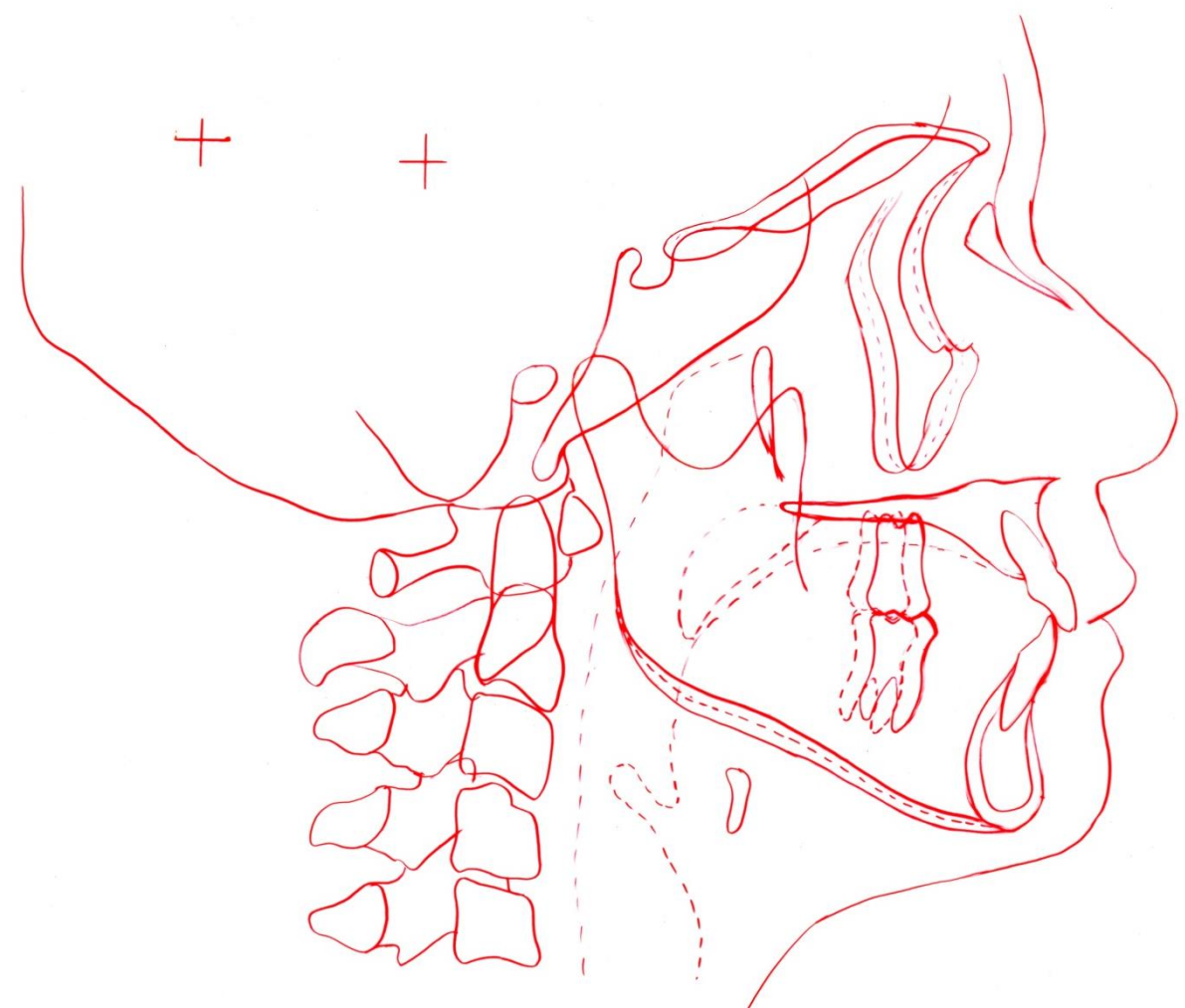

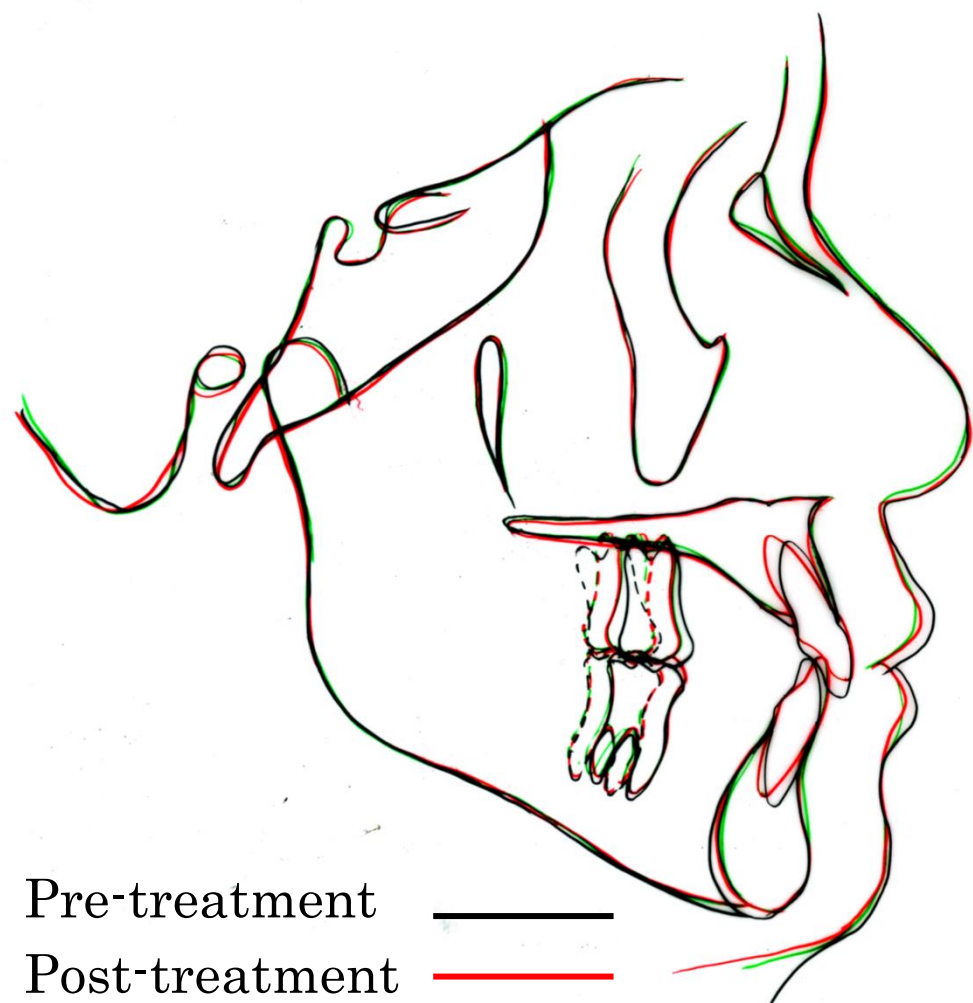

Pre-treatment —
Post-treatment —

