

Angle Class II div.1 scissors bite

ORTHODONTIST NAME

CODE : M

I = TWEED COURSE INSTRUCTOR, M = TWEED MEMBER, A = APPLICANT FOR MEMBERSHIP

DIFFERENTIAL DIAGNOSIS AND CLINICAL ANALYSIS

PATIENT'S FIRST NAME :

INI

LAST NAME :

BEGIN TX. AGE

19 Y 2 M

SEX

F

BIRTHDAY

Jan.28, 1991

TREATMENT TIME :

35 MONTHS

DATE						
	NORMAL	PRE-TX	PROGRESS	FINAL	POST-TX	
FMIA	67	55.0		57.0		
FMA	25	25.0		25.0		
IMPA	88	100		98.0		
SNA	82	83.0		83.0		
SNB	80	77.0		77.0		
ANB	2	6.0		6.0		
AO-BO	2mm	8.0 mm	mm	5.0 mm	mm	
OCC PLANE	10	5.0		7.0		
Z ANGLE	75	62.0		74.0		
UPPER LIP		10.0 mm	mm	11.0 mm	mm	
TOTAL CHIN		10.0 mm	mm	11.0 mm	mm	
POST. FACIAL HT.	45mm	48.0 mm	mm	48.0 mm	mm	
ANT. FACIAL HT.	65mm	67.0 mm	mm	67.0 mm	mm	
FAC. HT. INDEX	0.69	0.72		0.72		
FAC. HT. CHANGE	2:1	XXXX	/	/	/	
MAND. CUSPID WIDTH		27.0 mm	mm	mm	mm	
MAND. MOLAR WIDTH		51.0 mm	mm	mm	mm	

READOUT START

7 6 5 5 6 7

U

L

FINISH

U

L

DIAGNOSIS:

A. Skeletal :

B. Dental :

C. Perio :

D. Facial :



CRANIAL FACIAL ANALYSIS			
	Ceph.	Difficulty	
Normal Range	Value	Factor	Difficulty
FMA 22-28	25.0	5	0
ANB 1-5	6.0	15	15
Z-ANGLE 70-80	62.0	2	16
OCC. PLANE 8-12	5.0	3	9
SNB 78-82	77.0	5	5
PFH/AFH 0.65-0.75	0.72	3	0
C.F. Difficulty Total			45
TOTAL SPACE ANALYSIS			
		Difficulty	
Anterior		Factor	Difficulty
Tooth Arch Disc.	5.0	1.5	7.5
Headfilm Disc.	16.0	1	16.0
Total	21.0		
Mid Arch			
Tooth Arch Disc.	2.0	1.0	2.0
Curve of Spee	3.0	1.0	3.0
Total	5.0		
Horizontal Occlusal Disharmony			
(Class II)	6.0	2.0	12.0
Posterior			
Tooth Arch Disc.	16.0		
(-)expected Inc.	0.0		
Total	16.0	0.5	8.0
Space Analysis Total		Space Analysis	
	42.0	Difficulty Total	48.5
DIFFICULTY INDEX :			
C.F. Difficulty Total		45.0	Mild 0 - 60
Space Analysisi Difficulty Total		48.5	Moderate 60 - 120
Total Difficulty		93.5	Severe over 120

E. Habits :

1. Thumb Sucker
2. Tongue Thrust
3. Bruxism

F. Joint Health :

TRERATMENT PLANNING, TIMING
EXTRACTIONS:
MAXILLARY

RIGHT 4 LEFT 4

MANDIBULAR

RIGHT 5 LEFT 5

(Please Indicate Missing Teeth)

Oral Photos



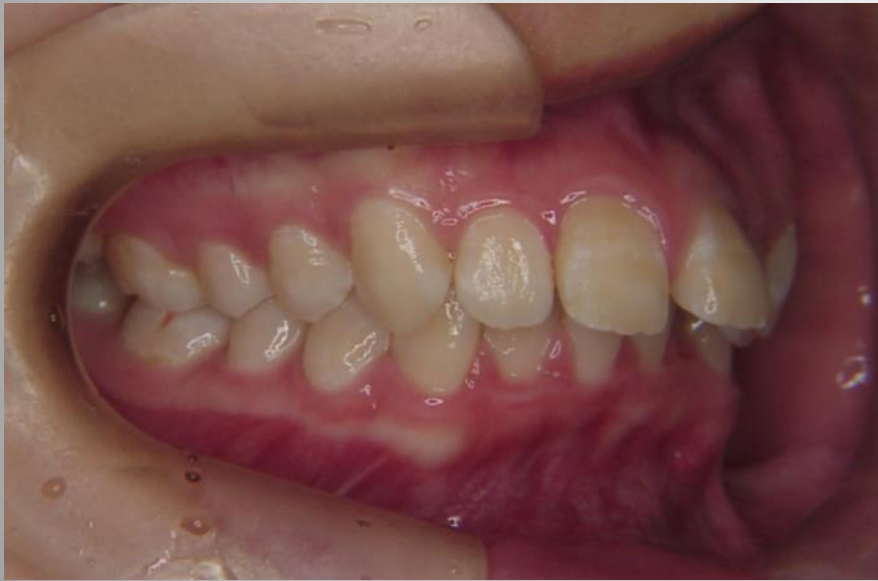

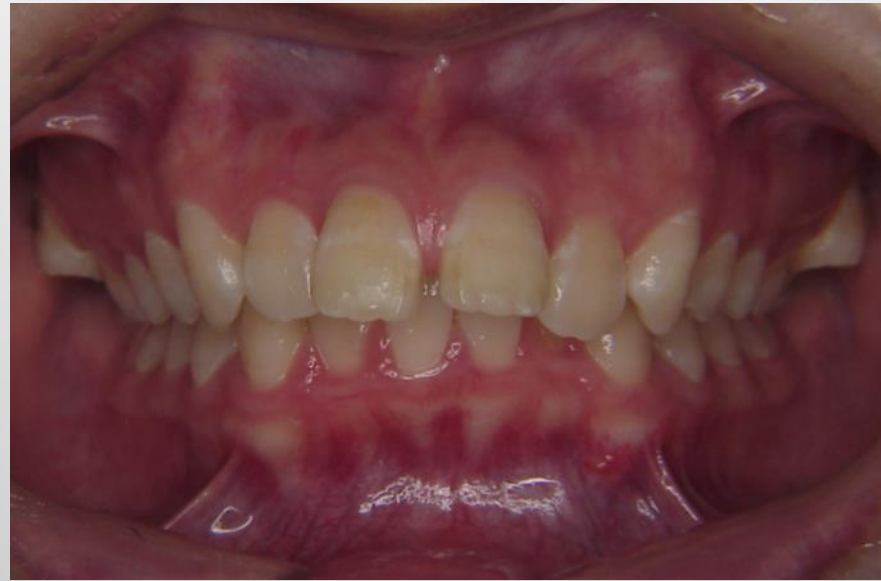

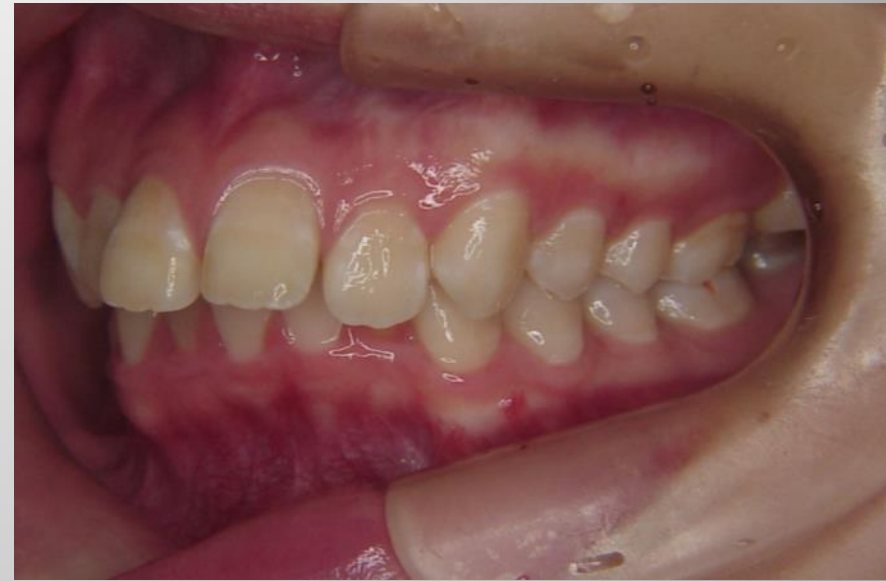

Pre Treatment

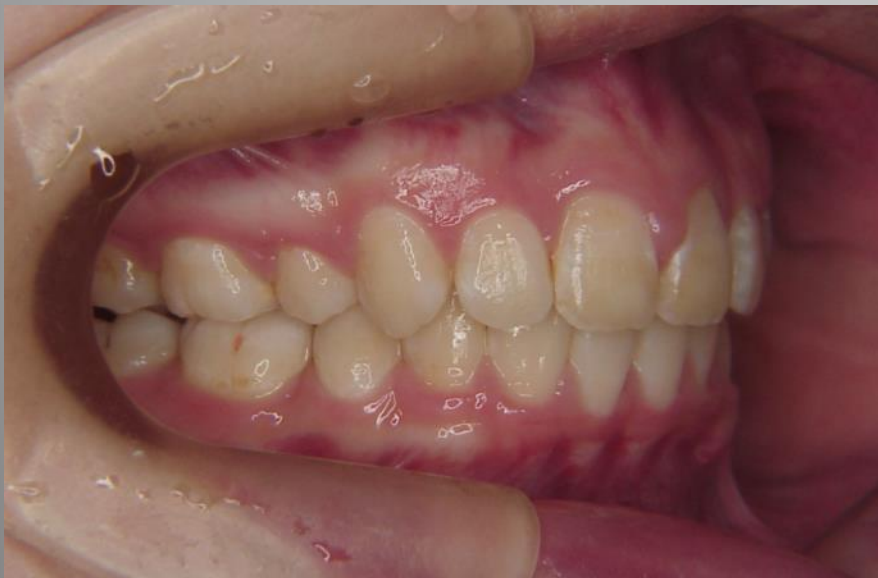

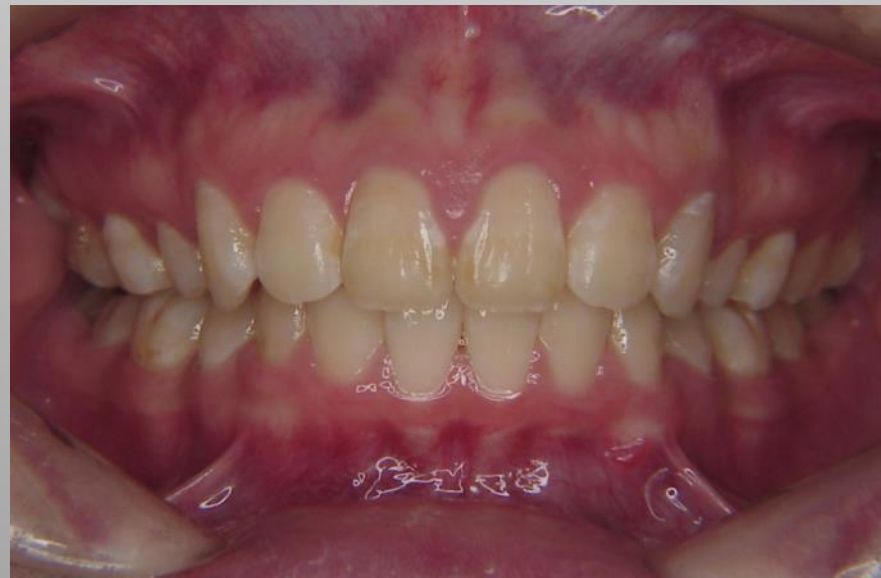

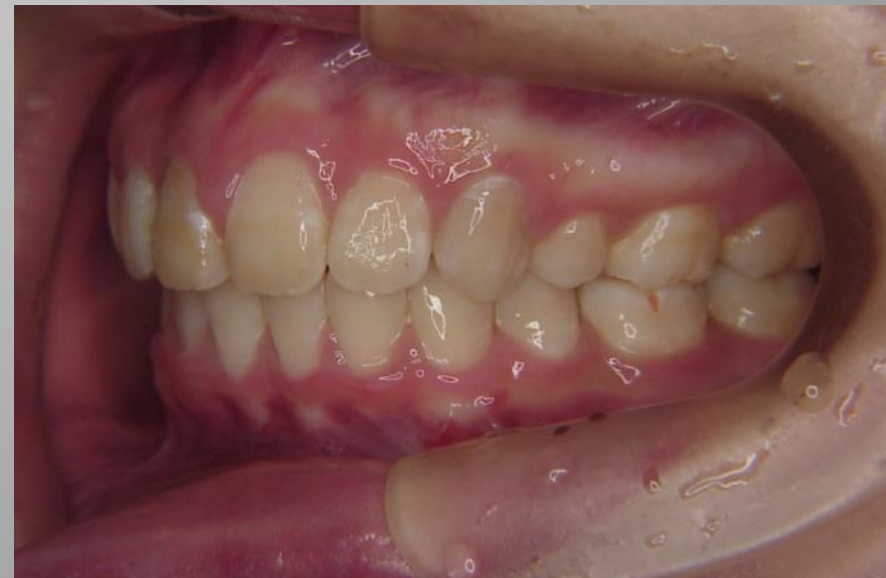

Post Treatment

Oral Photos



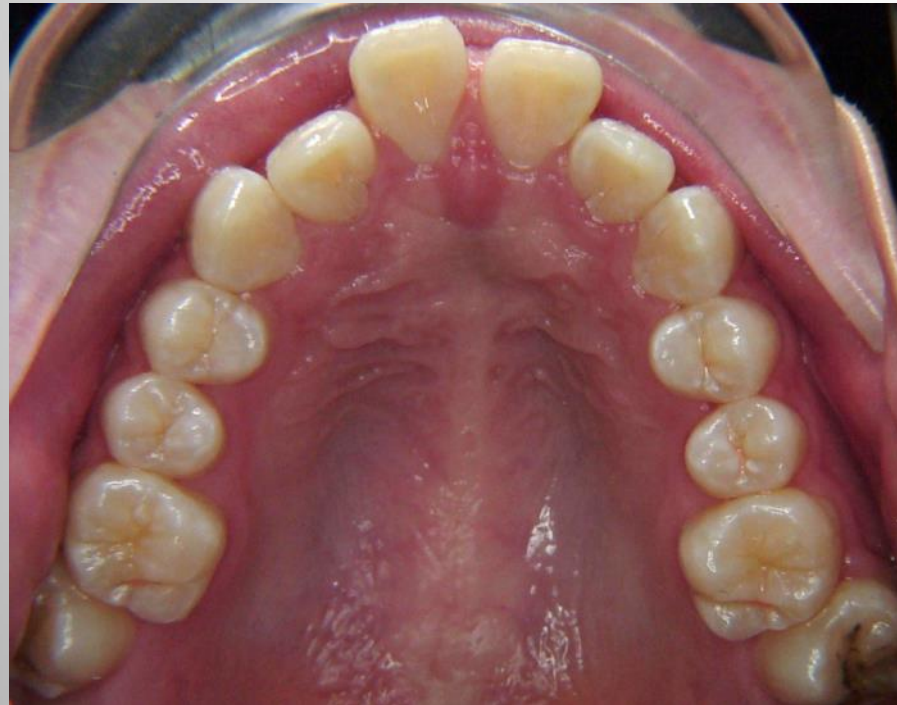

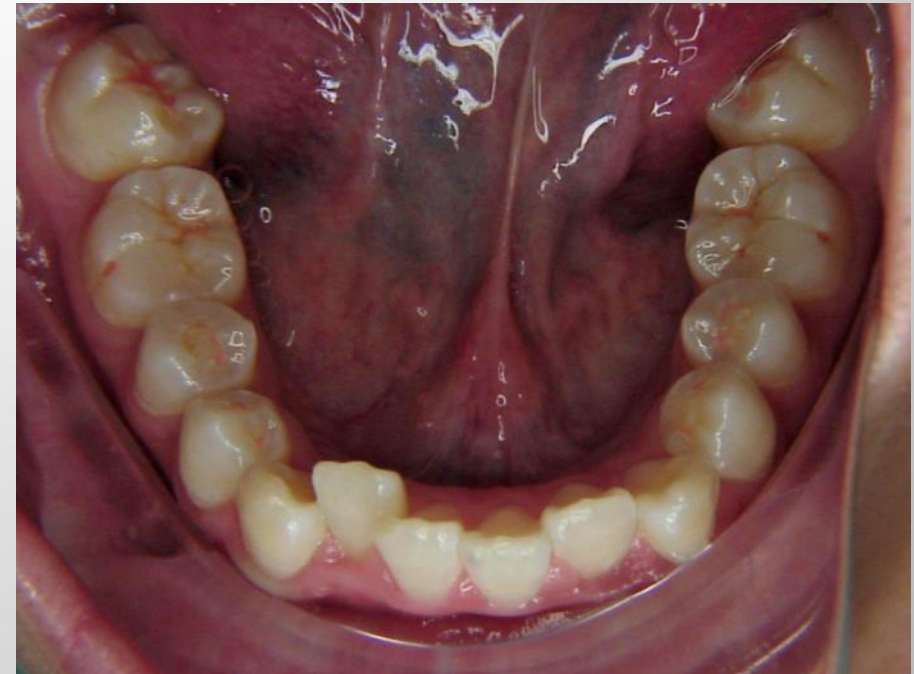

Pre Treatment



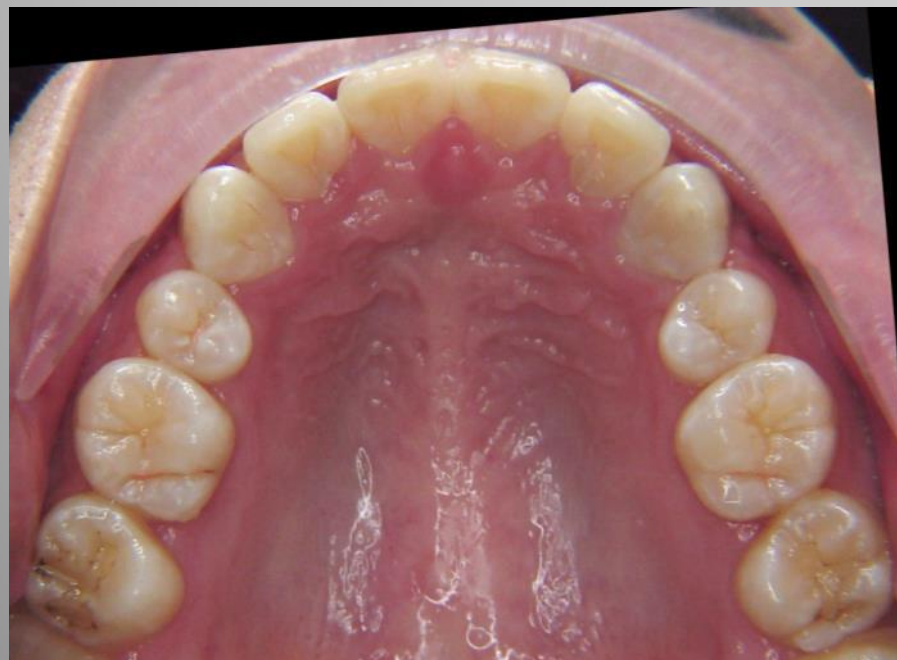

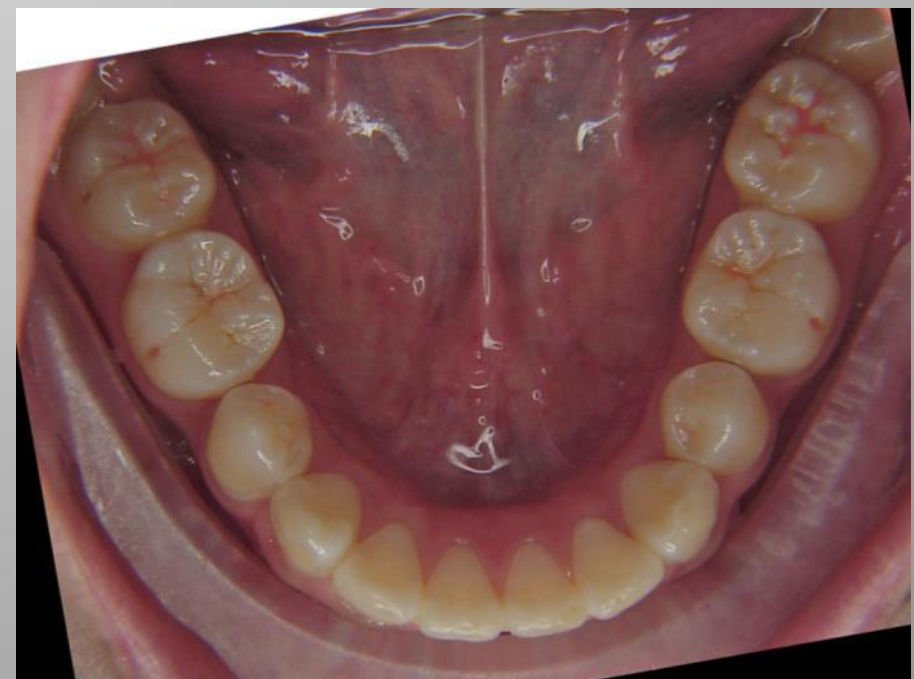

Post Treatment

Panorama X ray Photos



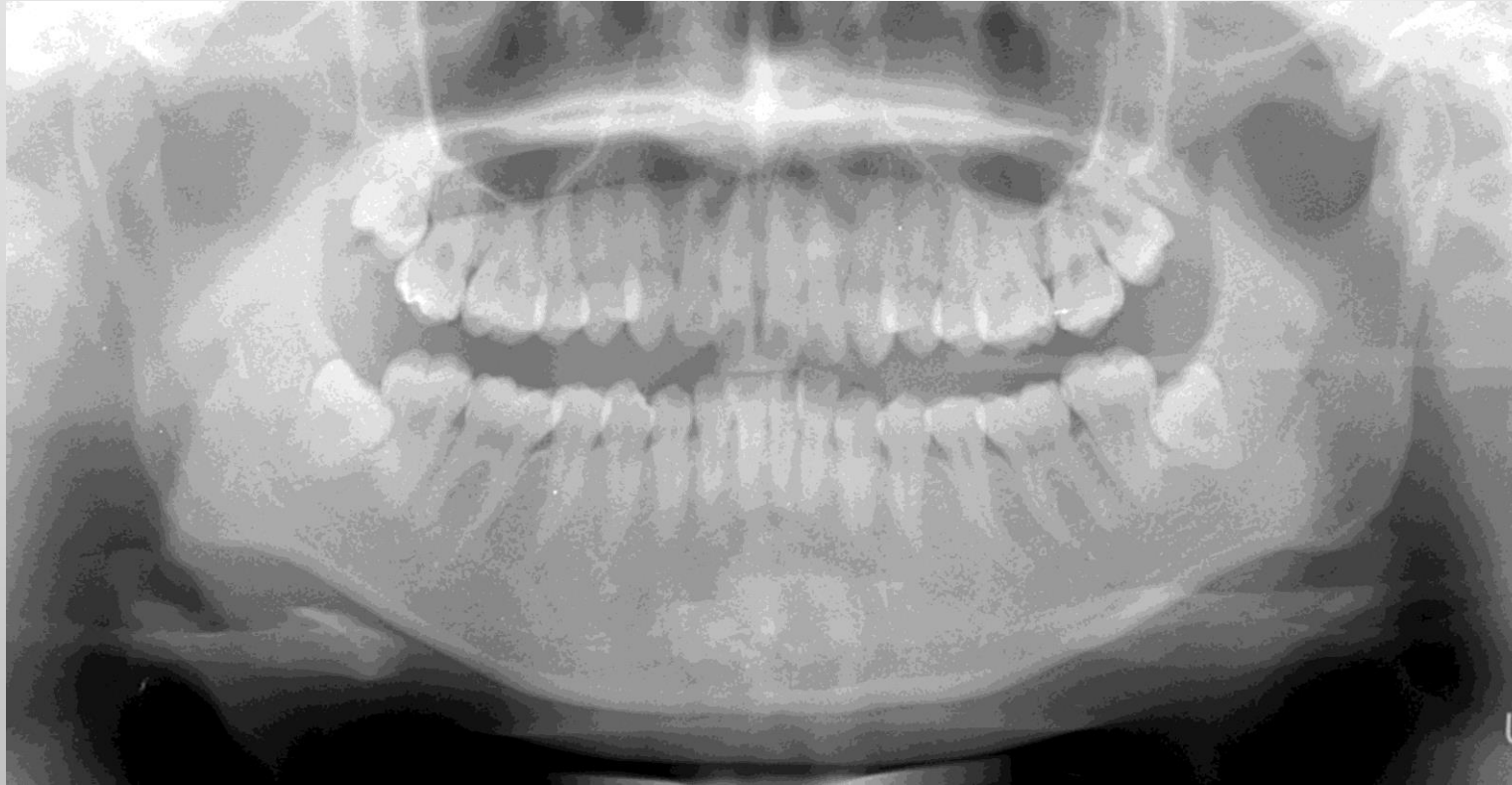

Pre Treatment



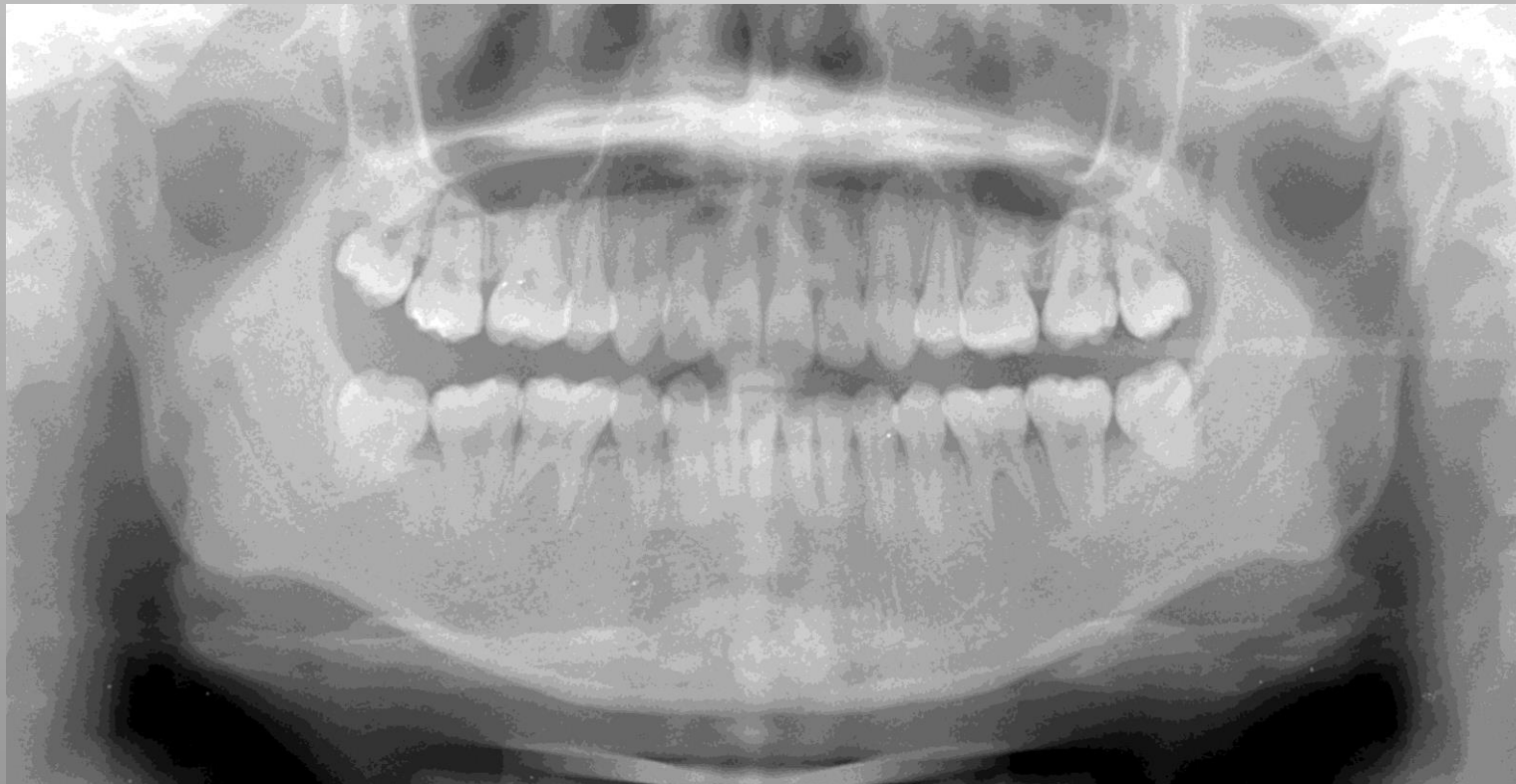

Post Treatment



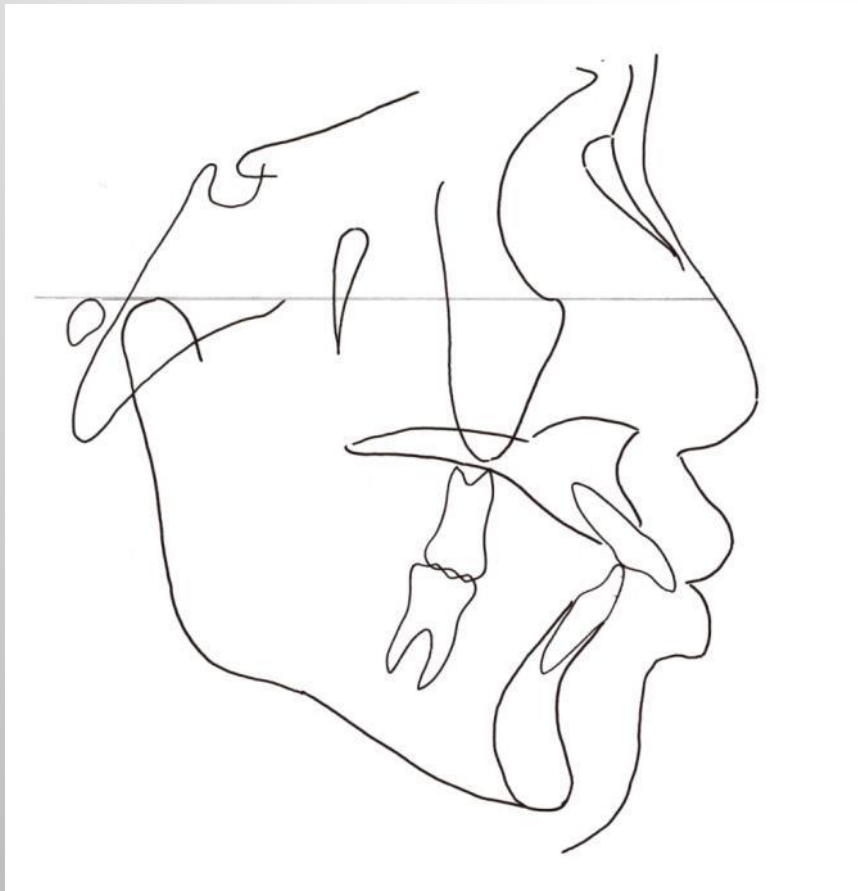

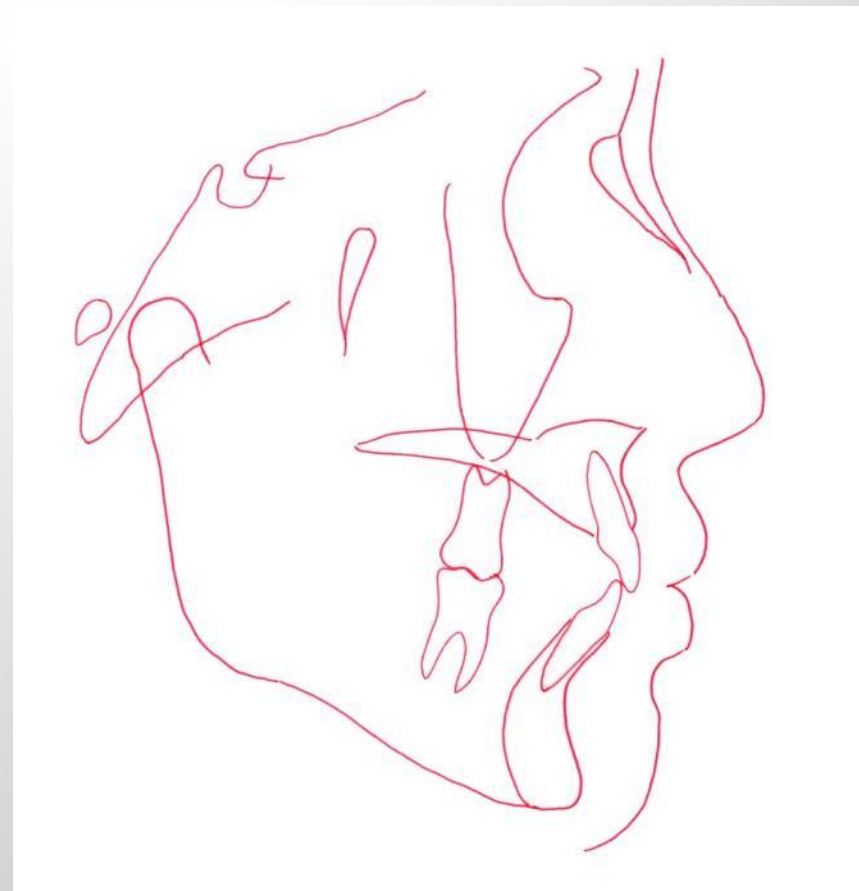

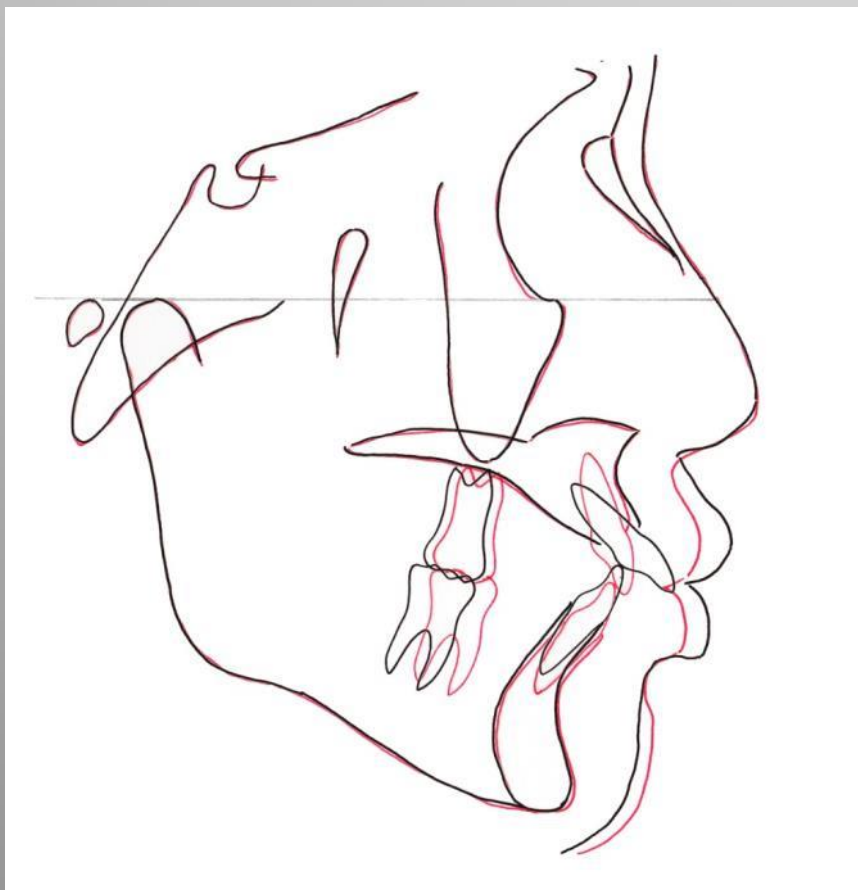

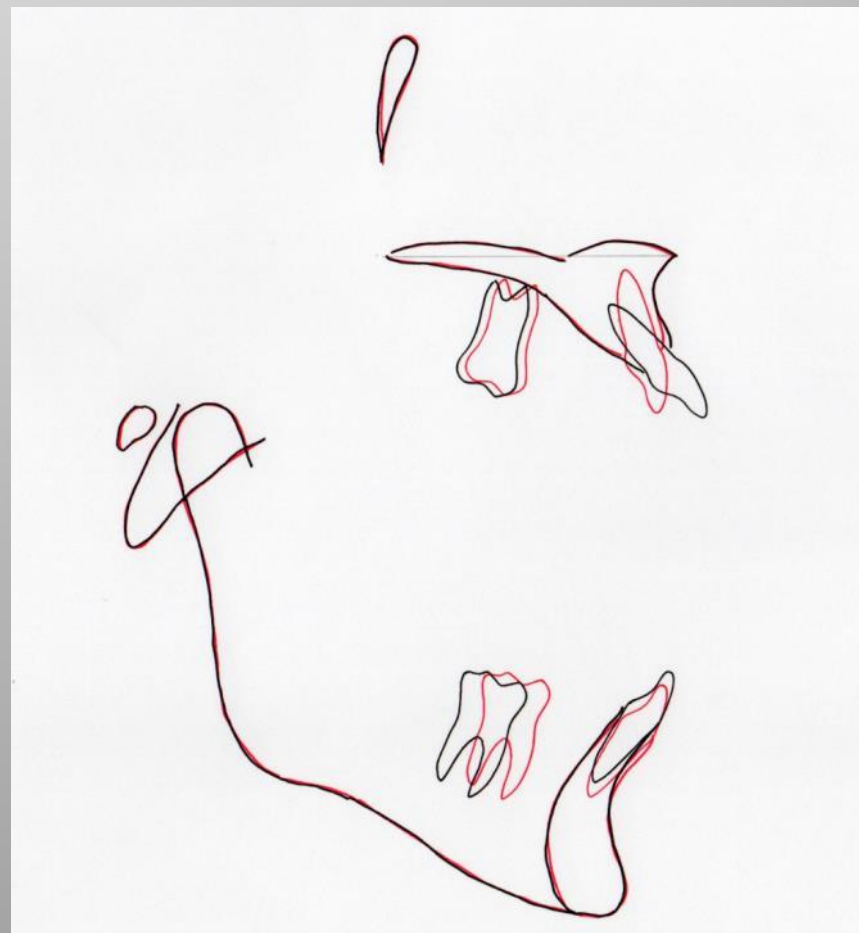

Pre-treatment ———
 Post-treatment ———